More Examples of Major or "Take" Reactions to Smallpox Vaccination

Formation by days 6-8 post-vaccination of a papule, vesicle, ulcer, or crusted central lesion, surrounded by an area of induration signifies a response to vaccination; this event is referred to as a major reaction or a "take," and usually results in a scar.



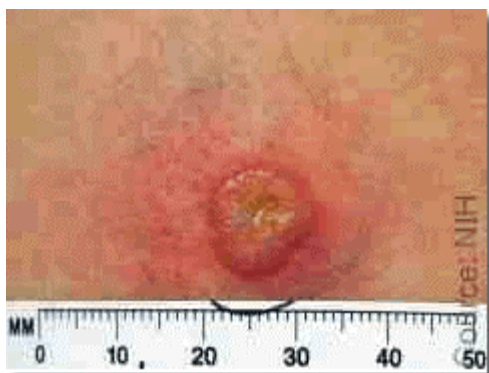

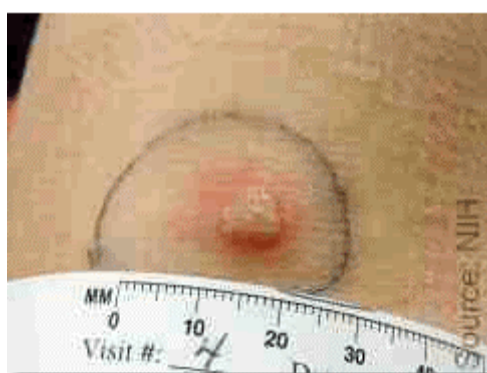

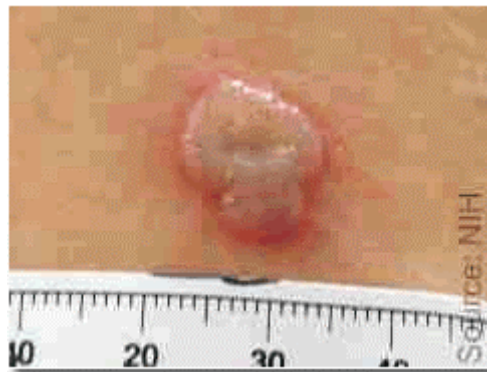

Normal reactions include a wide spectrum of cutaneous presentations:



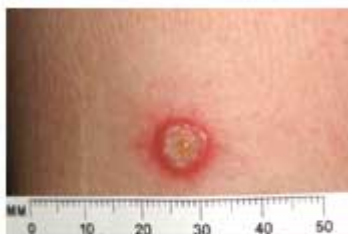

Normal Reaction



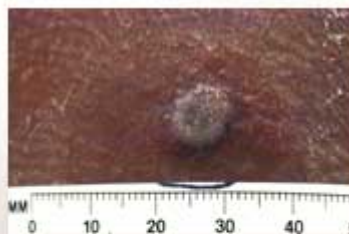

Normal Reaction



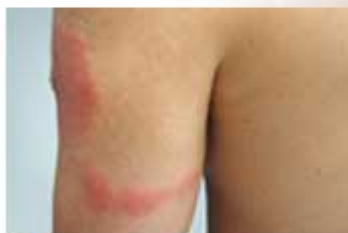

Normal with Lymphangitis



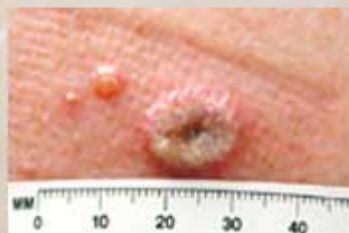

Normal with Satellite Lesions